# FISIOTERÀPIA EN LA SÍNDROME DEL DOLOR MIOFASCIAL DEL MEMBRE INFERIOR

# PSOES ILÍAC



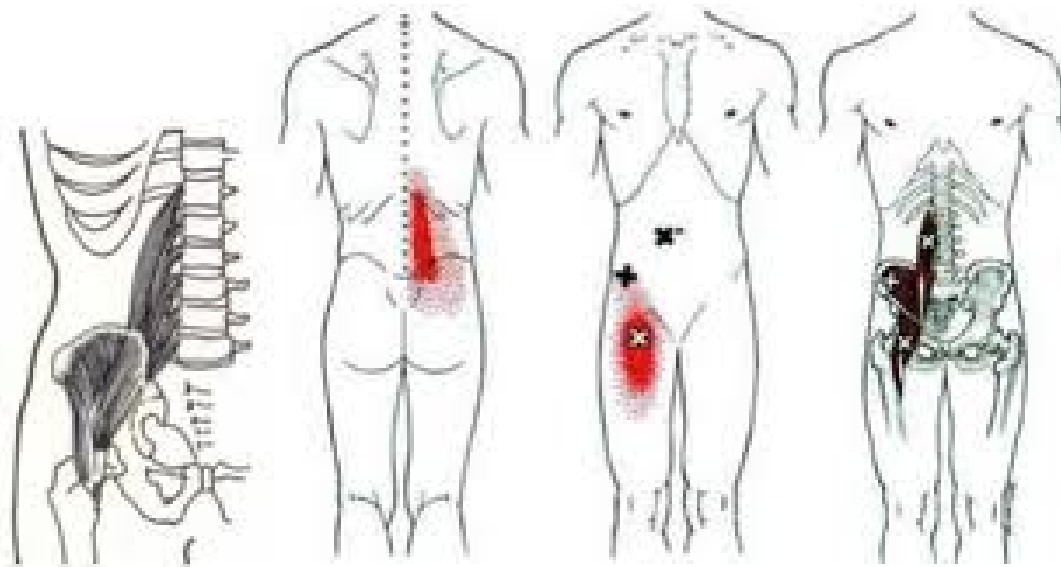

# PSOES ILÍAC



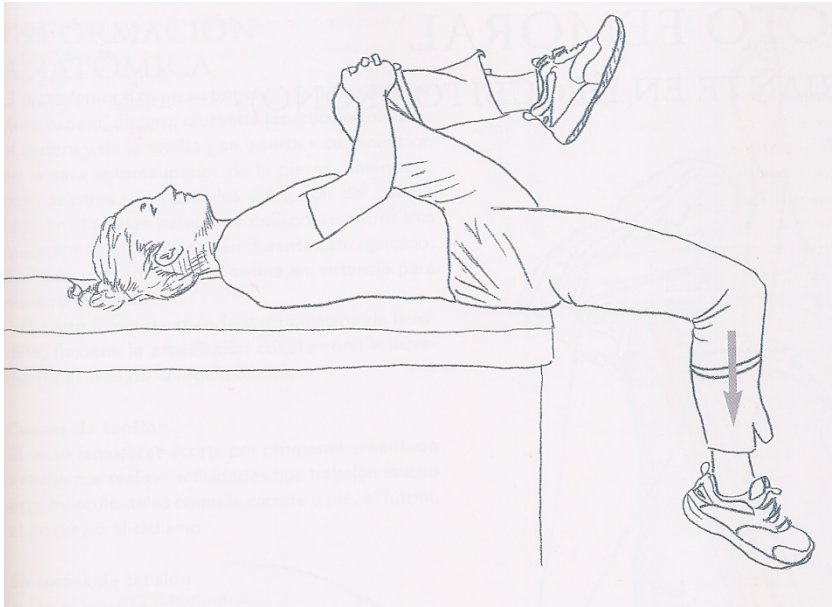

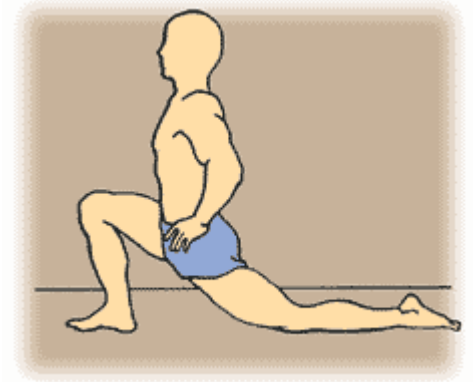

# PIRAMIDAL



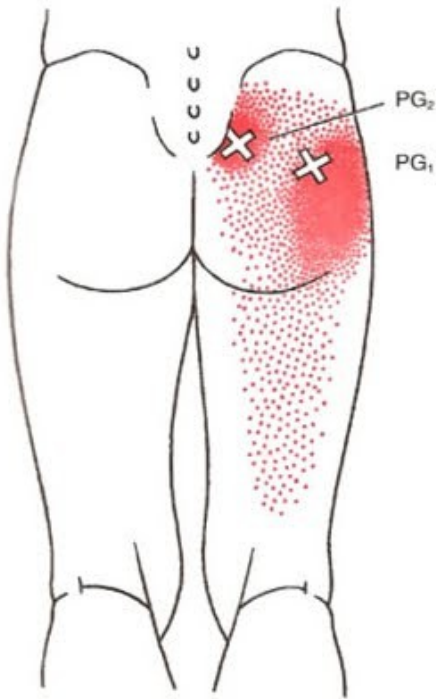

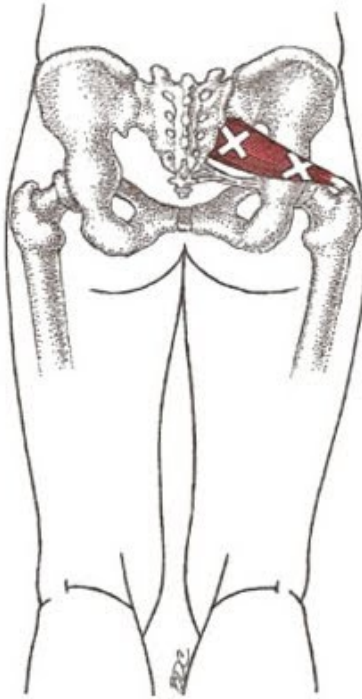

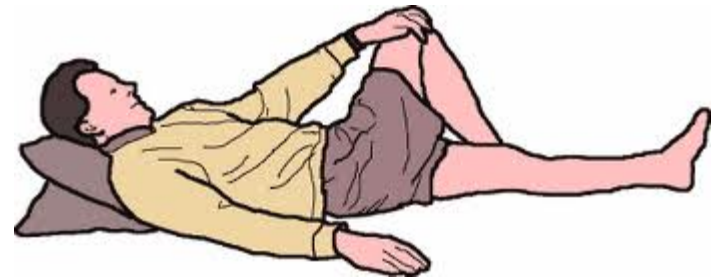

# GLUTI MAJOR



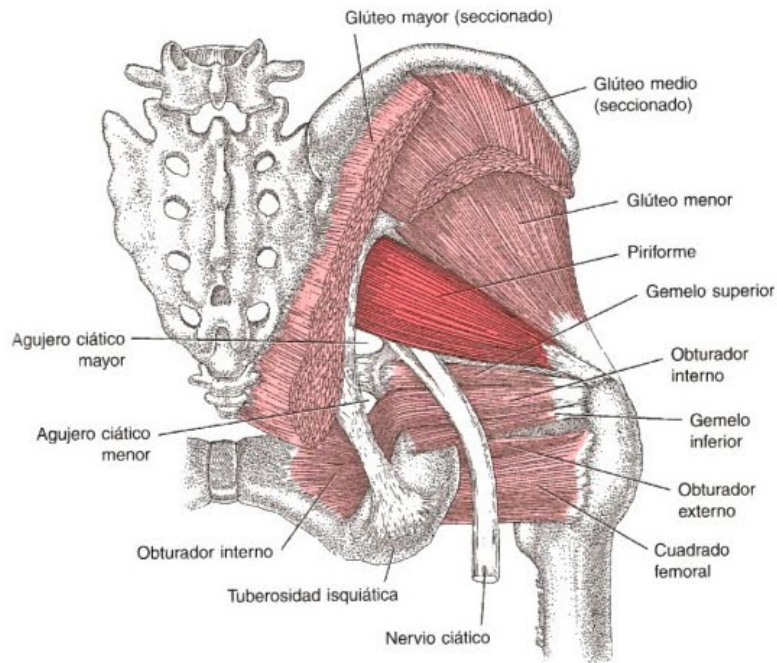

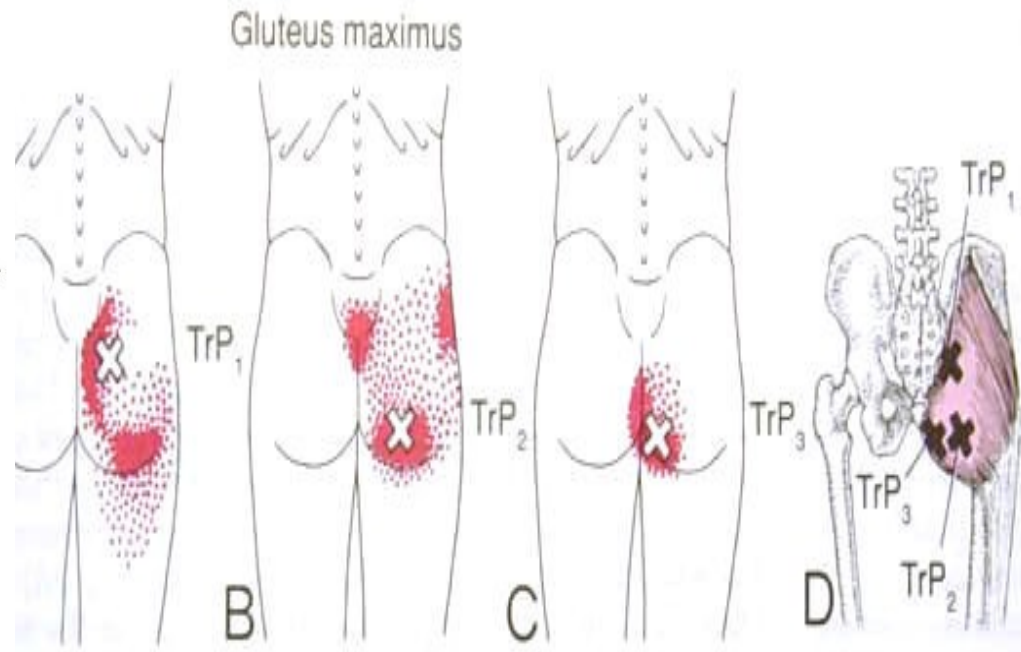

# GLUTI MITJÀ

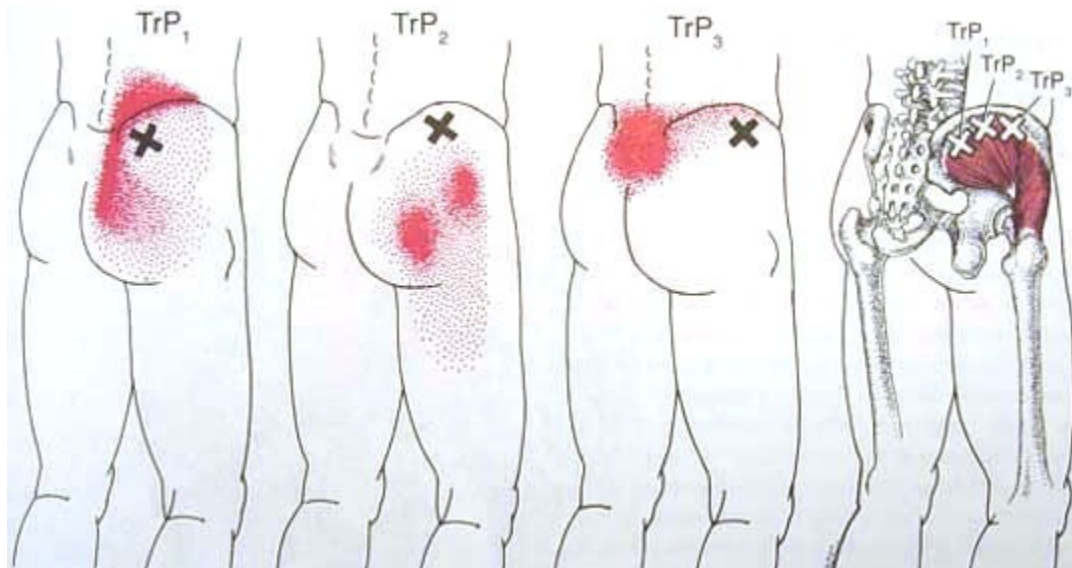

# GLUTI MENOR



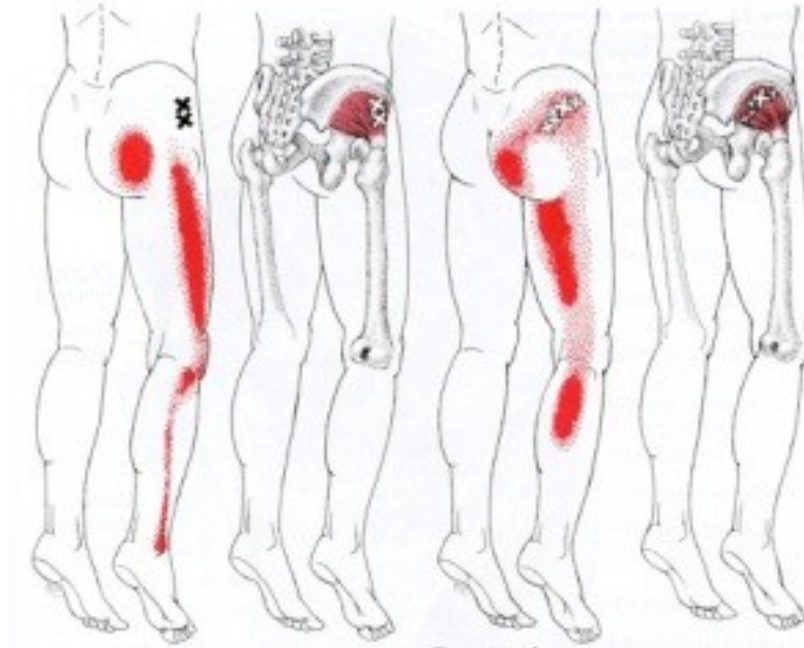

# QUÀDRICEPS



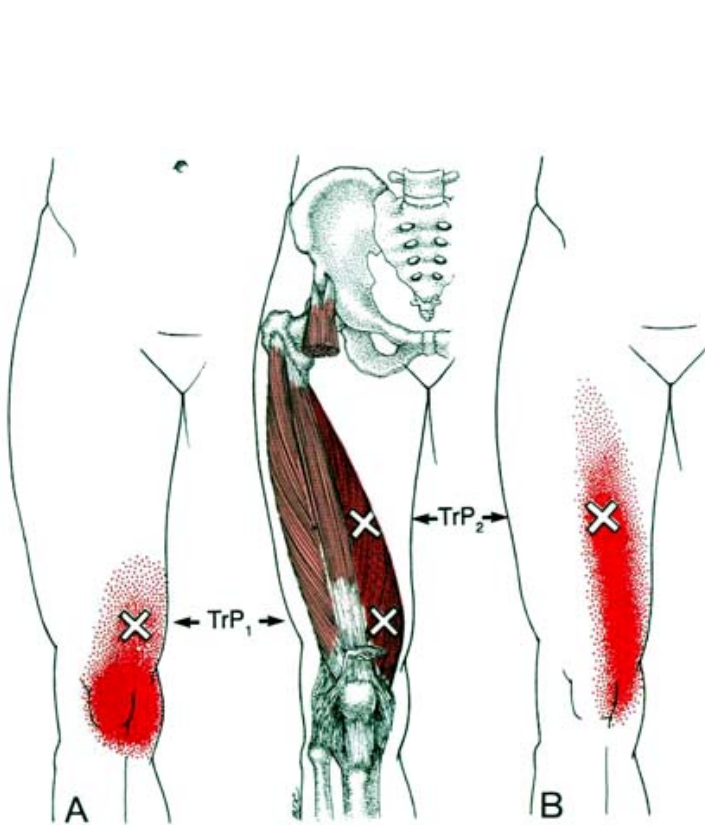

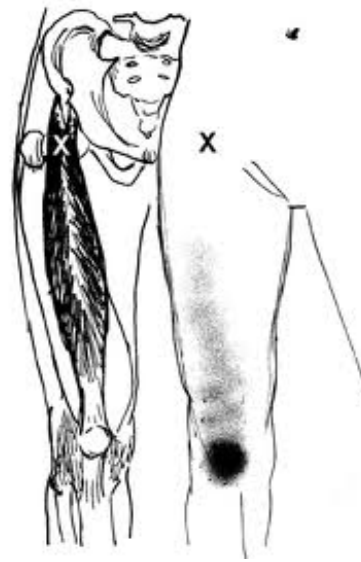

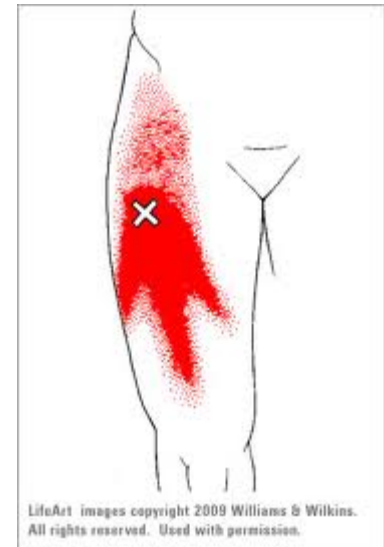

# SARTORI

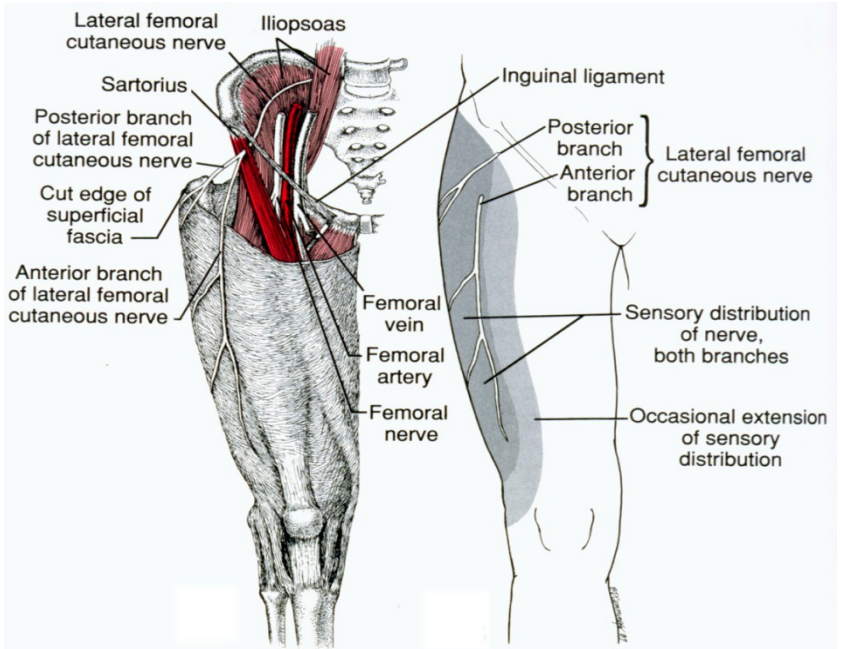

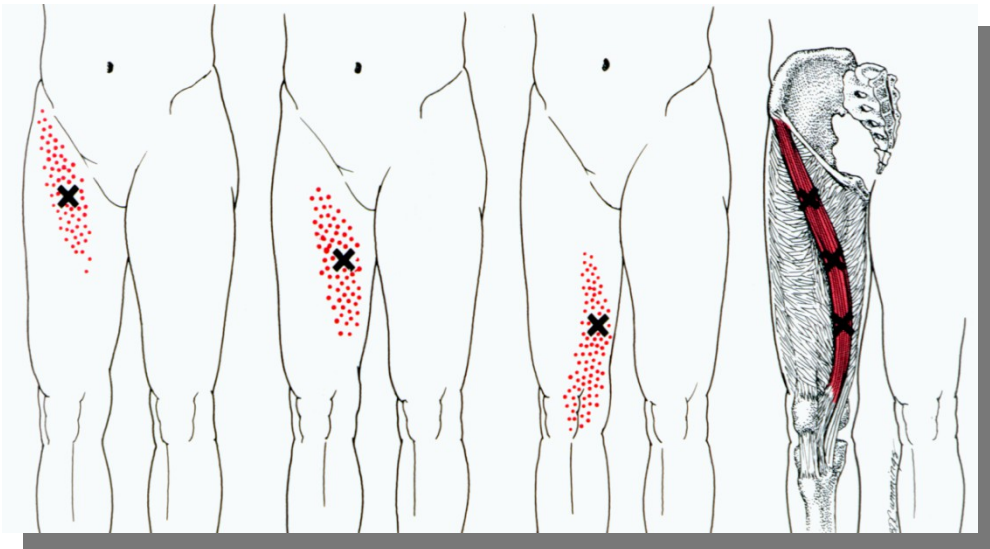

Meràlgia parestèsica del femorocutani

# ISQUIOTIBIALS



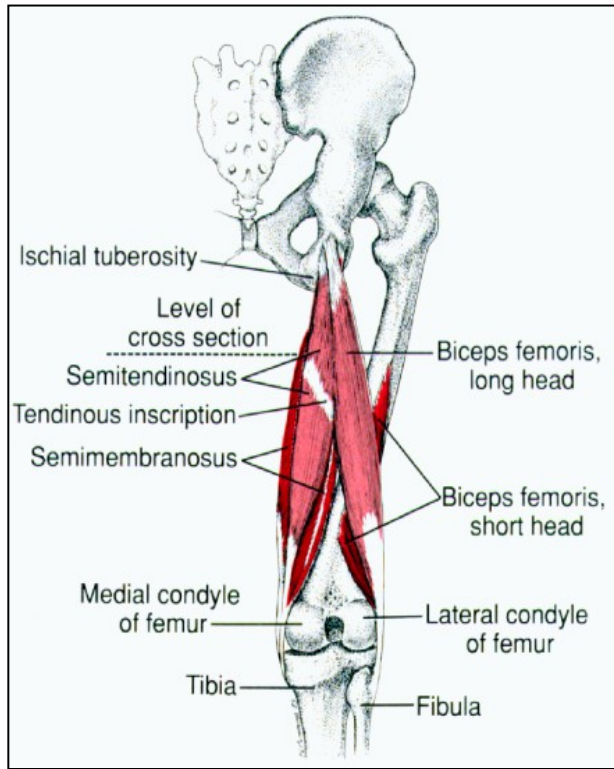

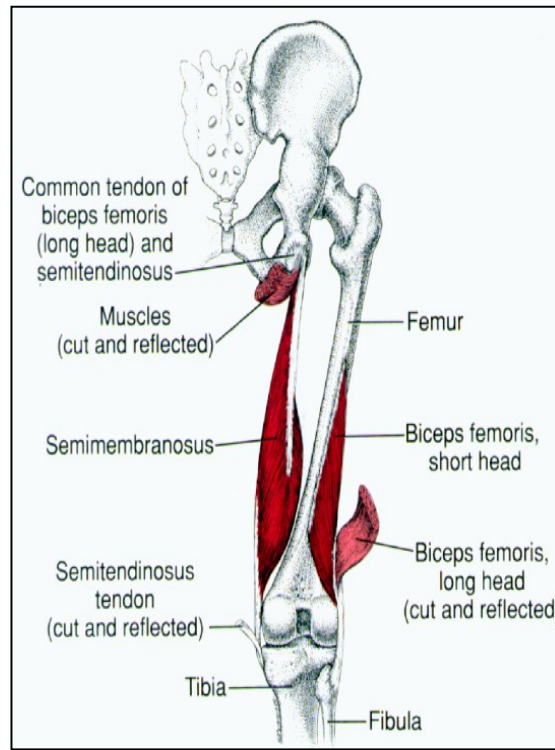

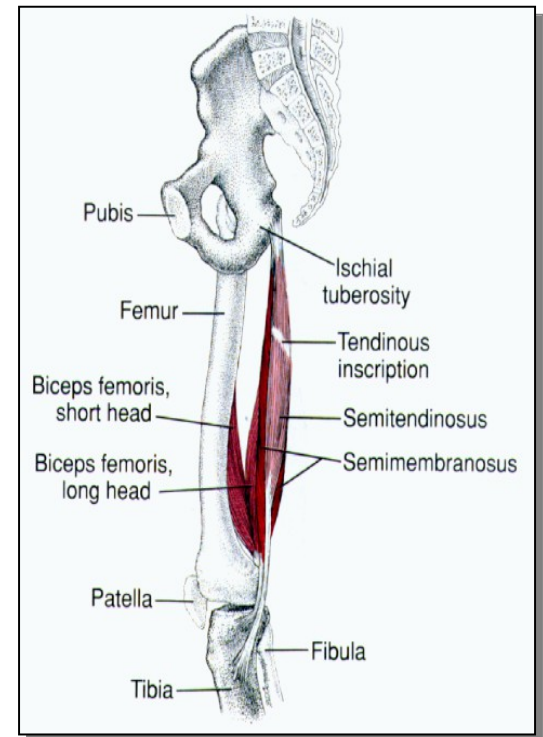

# ISQUIOTIBIALS

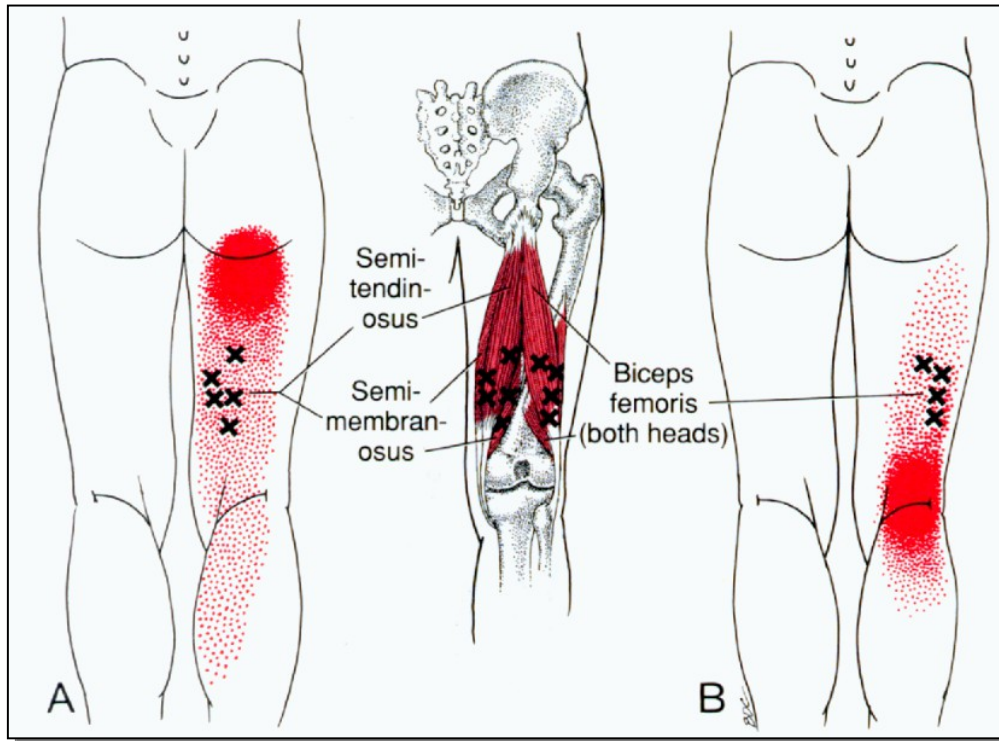

# ADDUCTORS

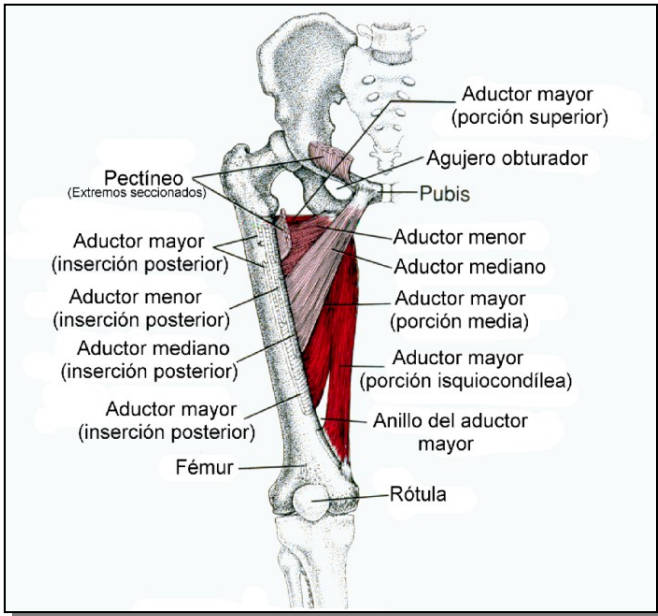

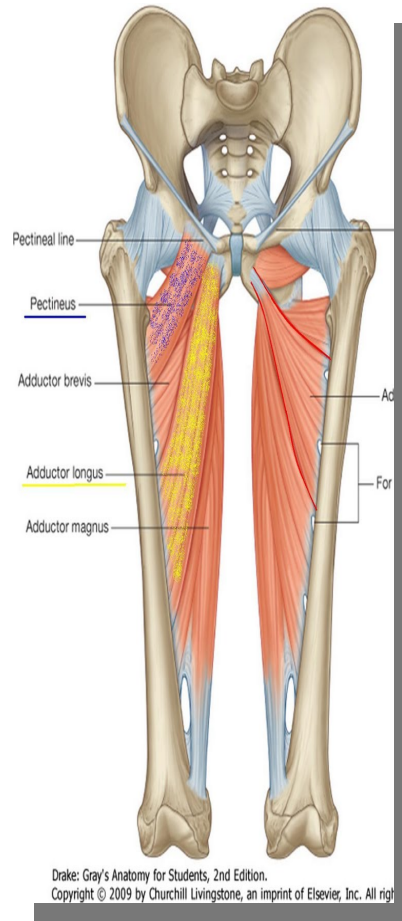

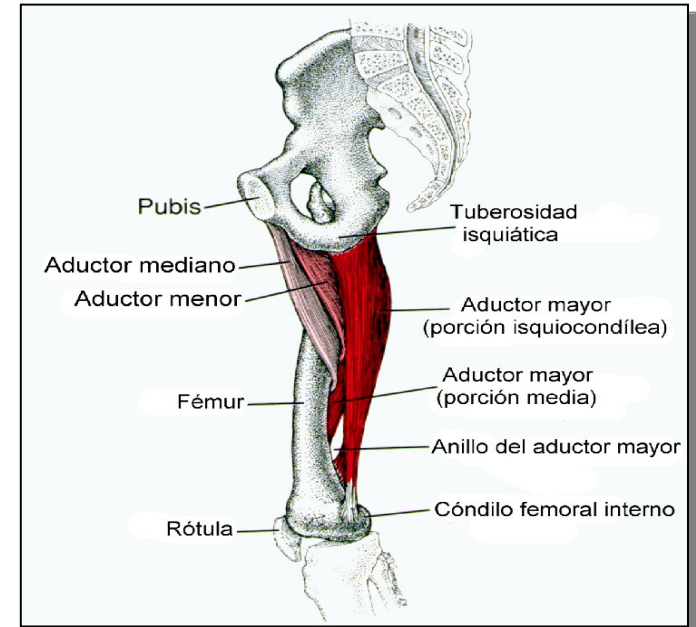

# ADDUCTORS

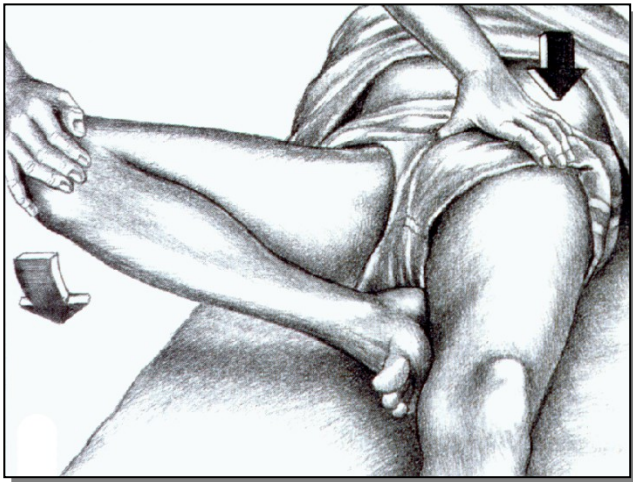

NORMAL



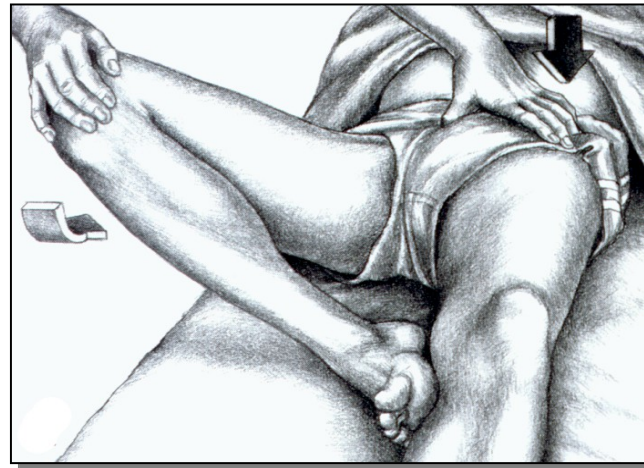

RESTRINGIT

# ADDUCTORS. ADDUCTOR MAJOR



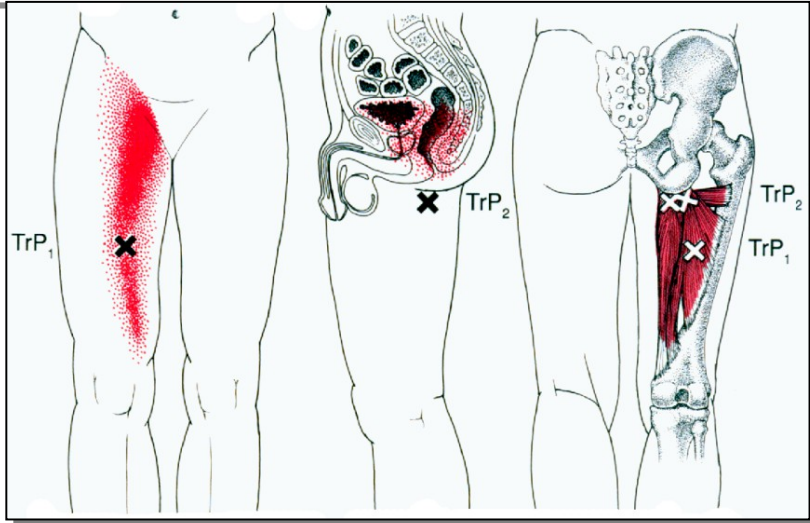

ADDUCTOR MAJOR

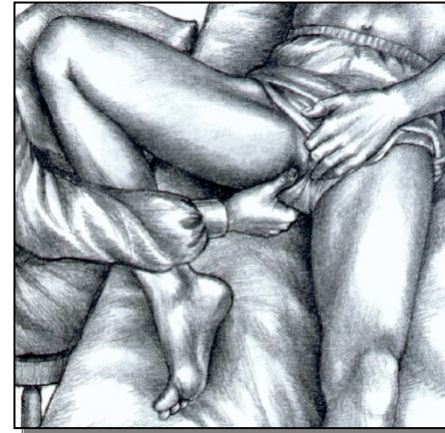

PALPAR

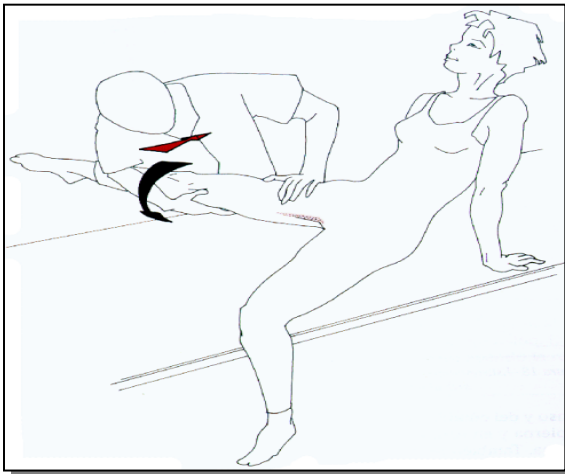

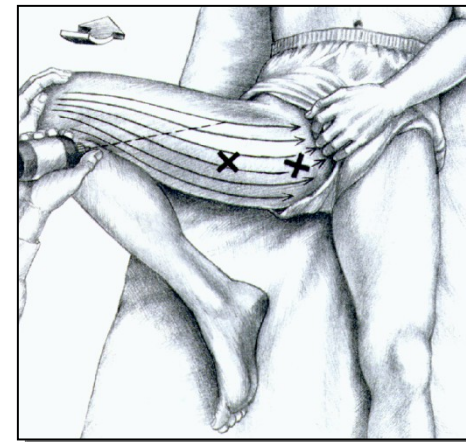

S&S

# RECTE INTERN O GRÀCIL



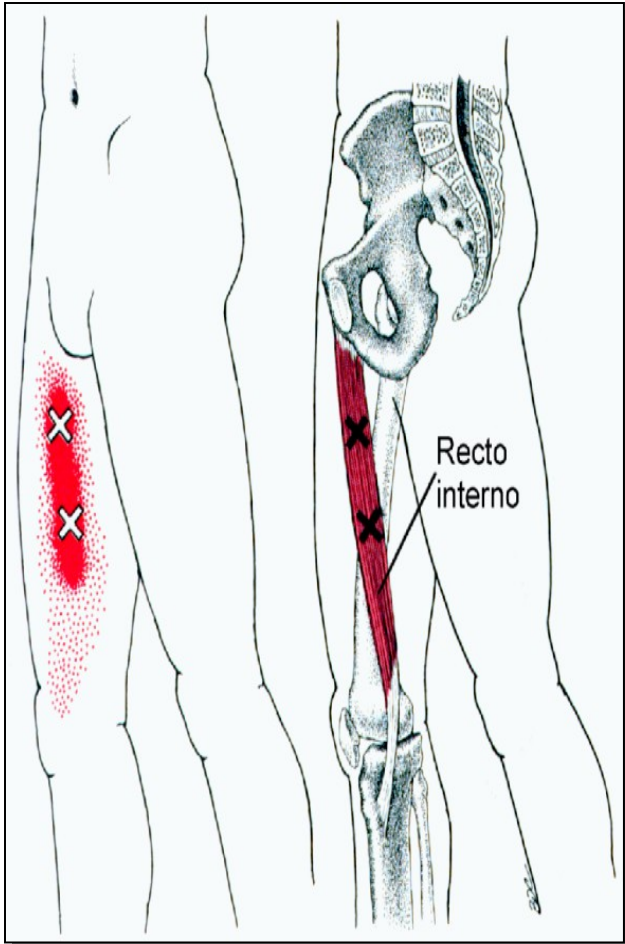

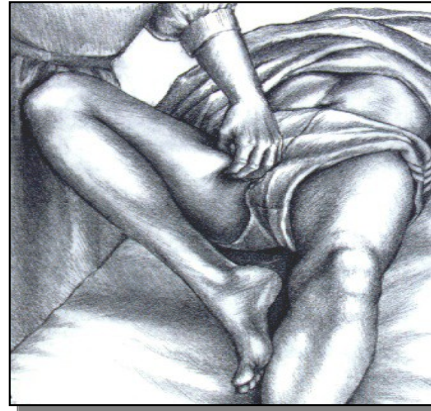

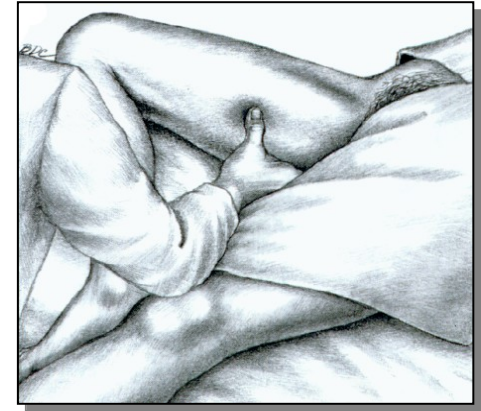

PALPACIÓ



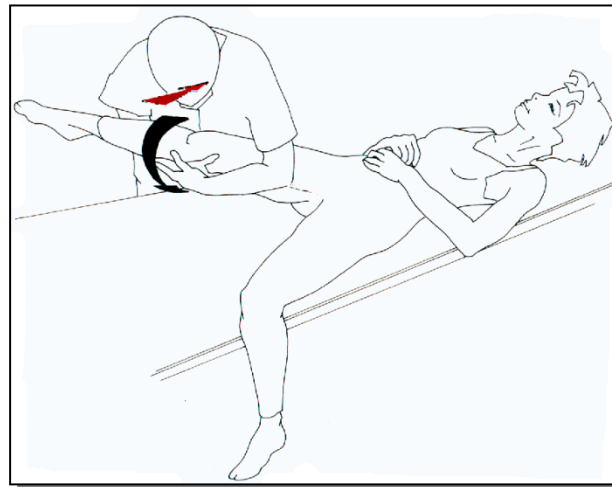

ESTIRAMENT



# BESSONS



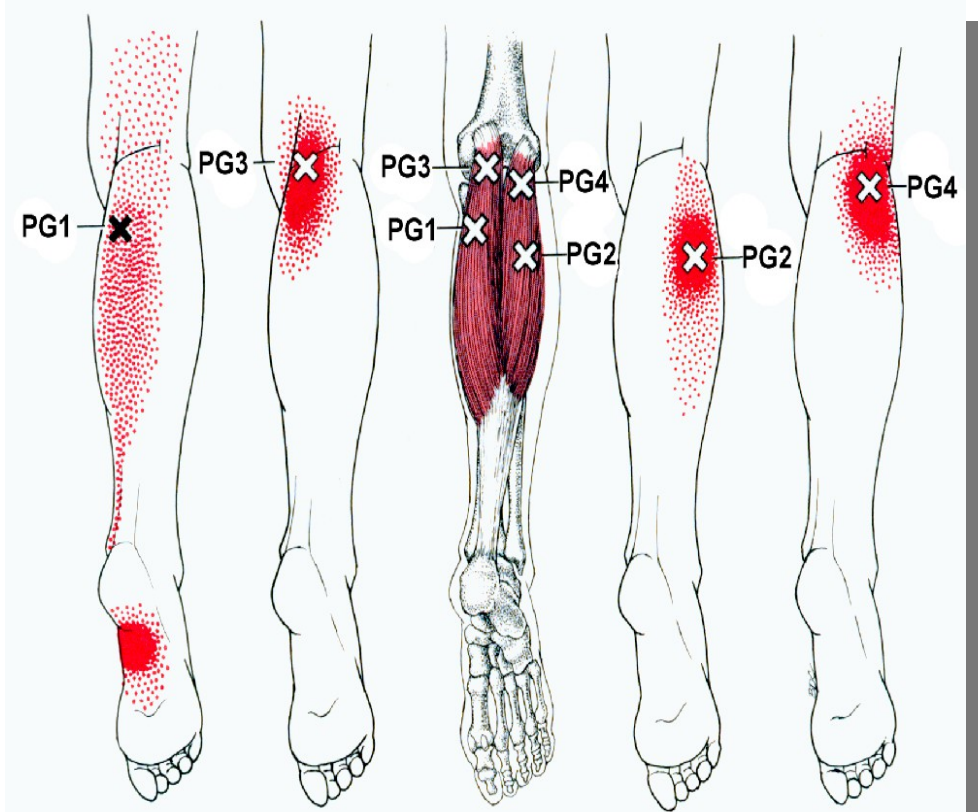

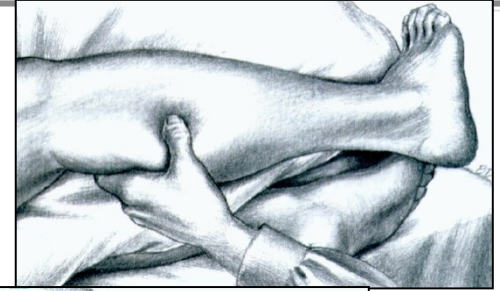

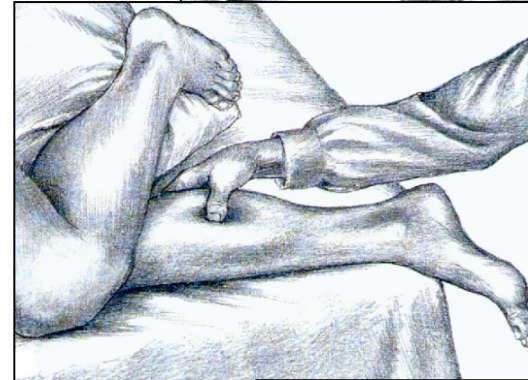

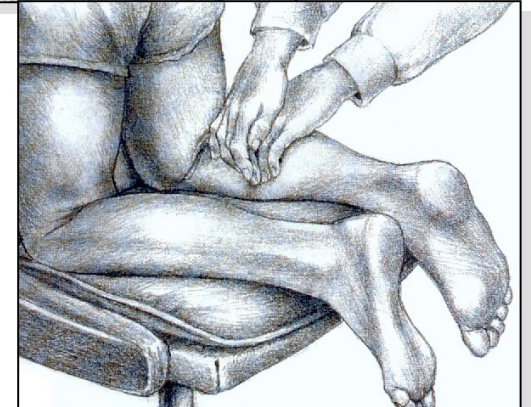

# BESSONS



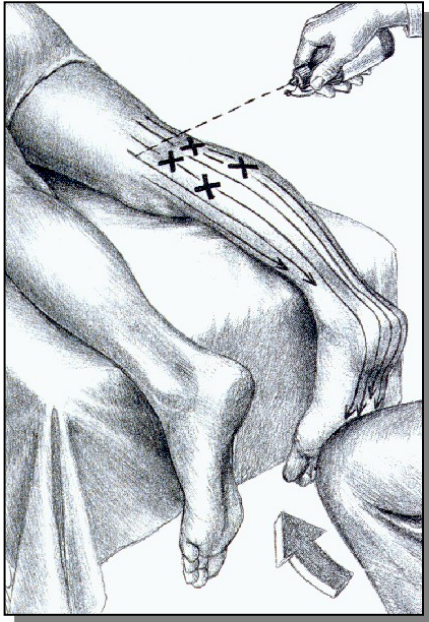

S&S

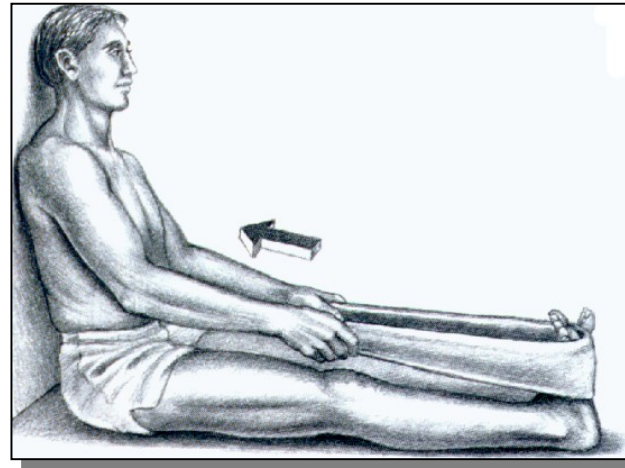

Autoestirament



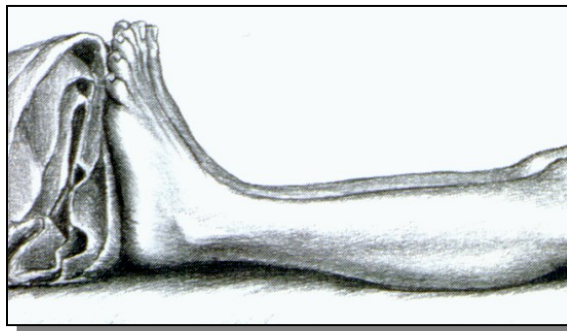

Prevençió de l'acurtament

# PERONEALS



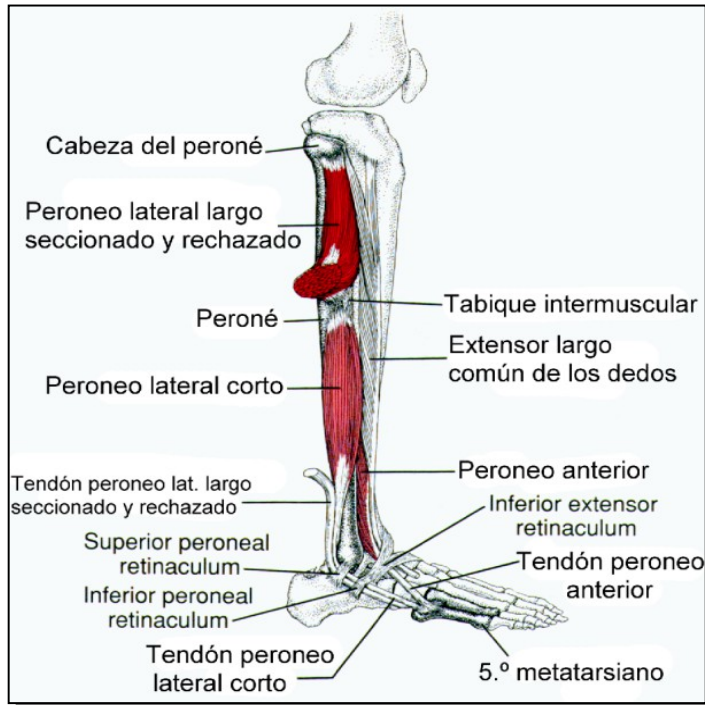

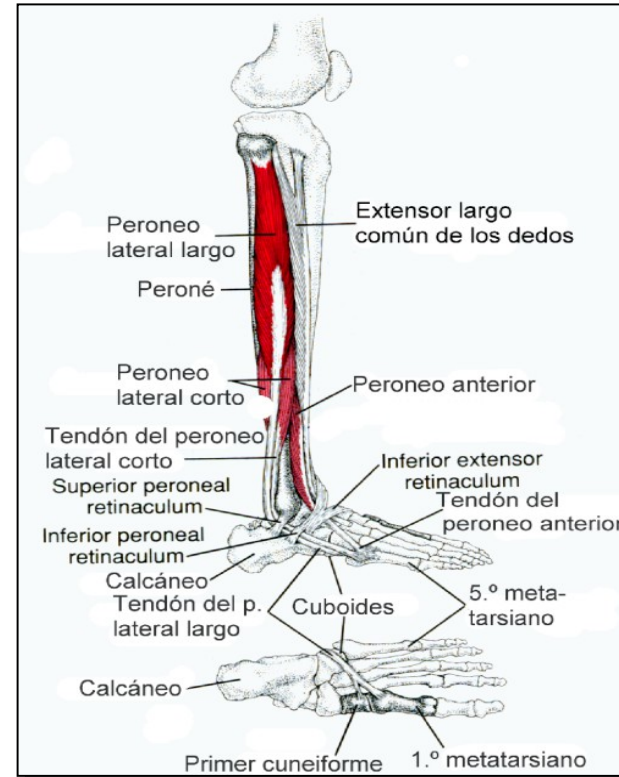

# PERONEALS

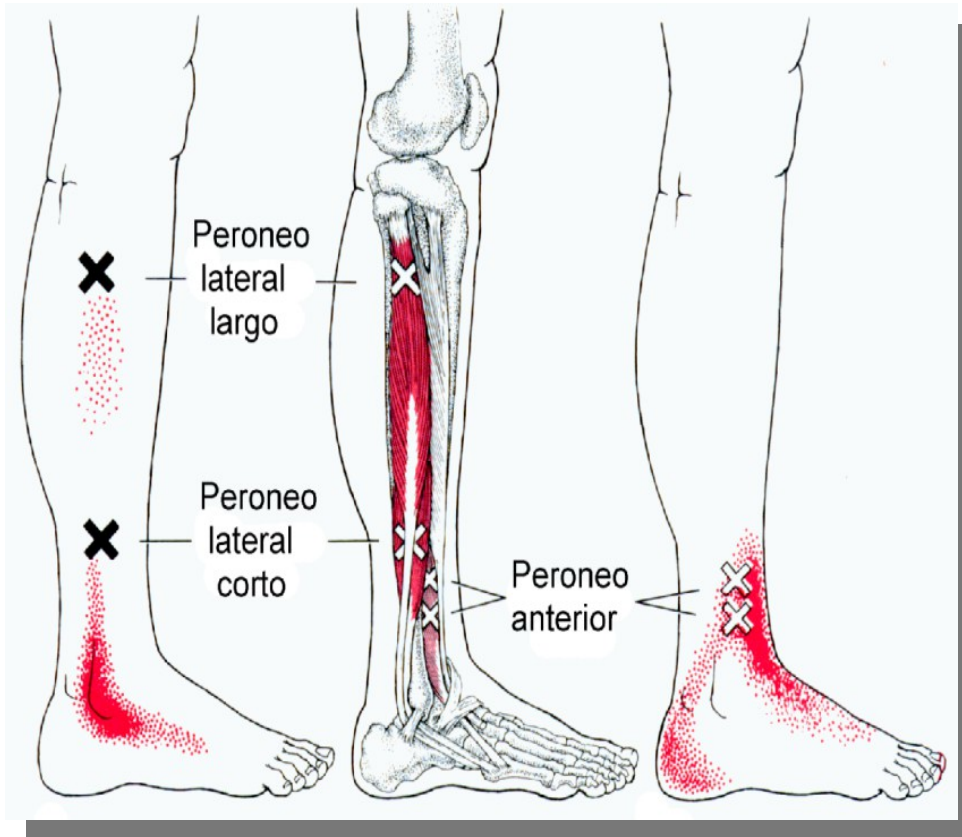

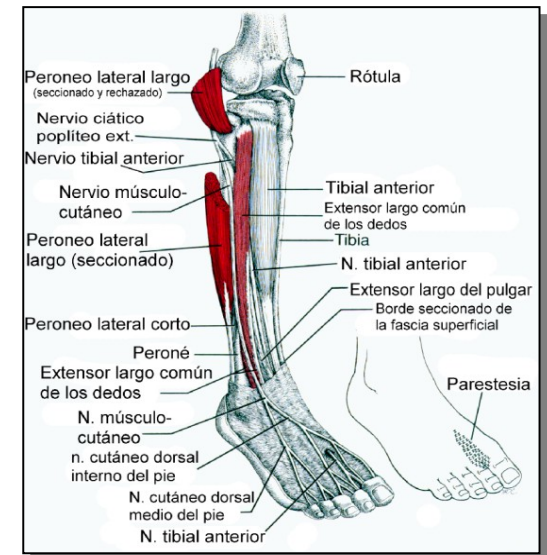

Atrapament del nervi tibial anterior

# TIBIAL ANTERIOR

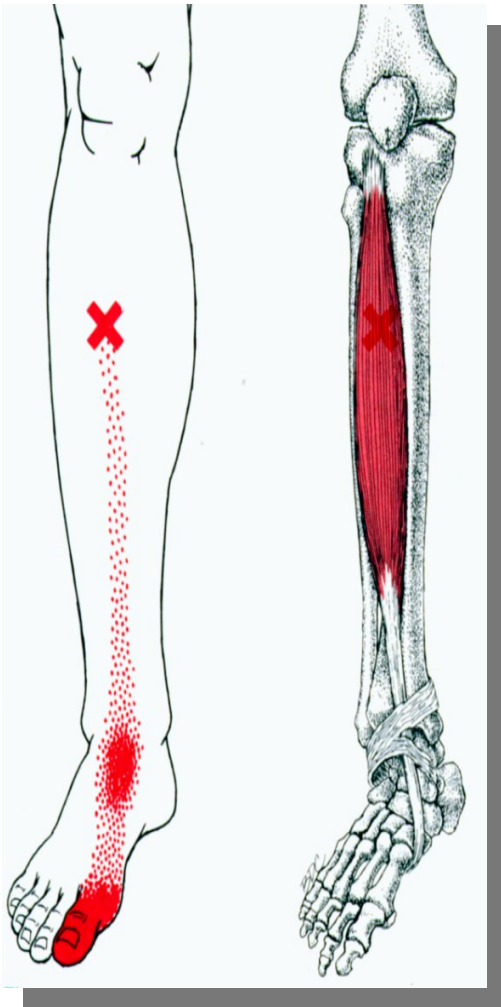

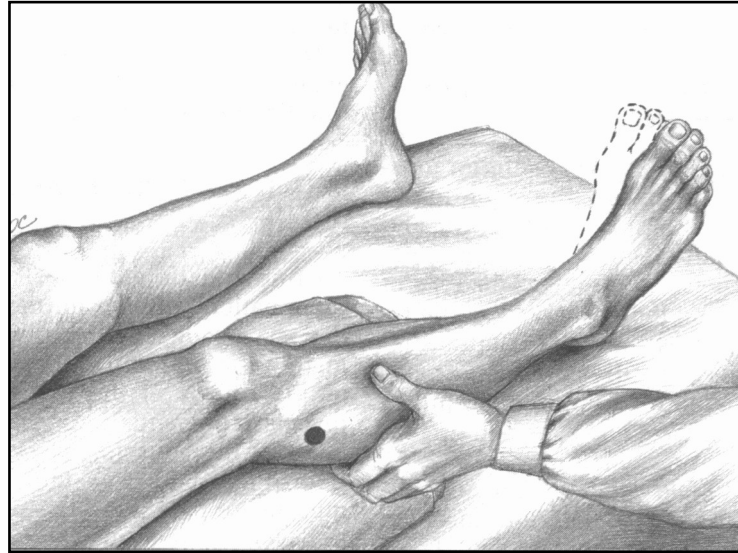

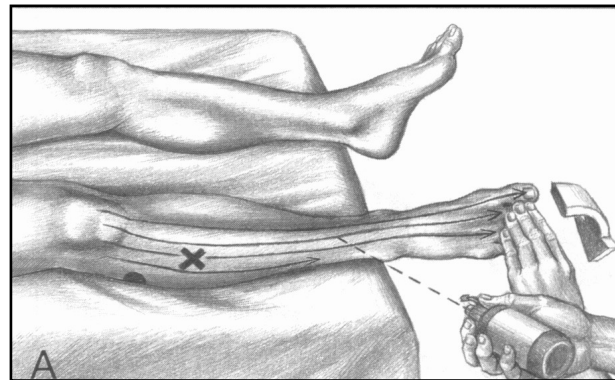

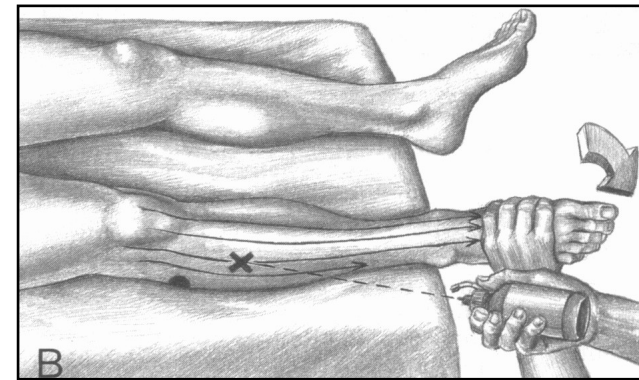

# TIBIAL POSTERIOR





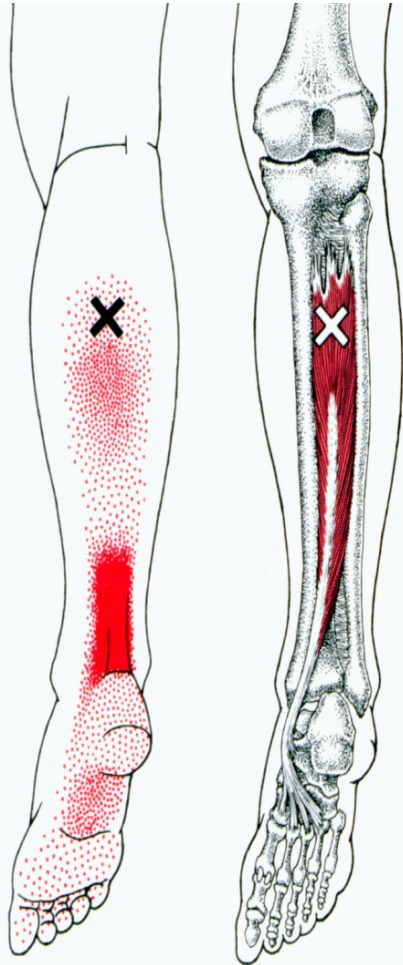

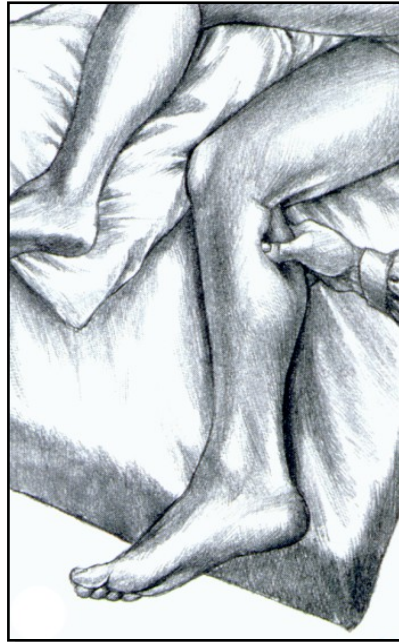

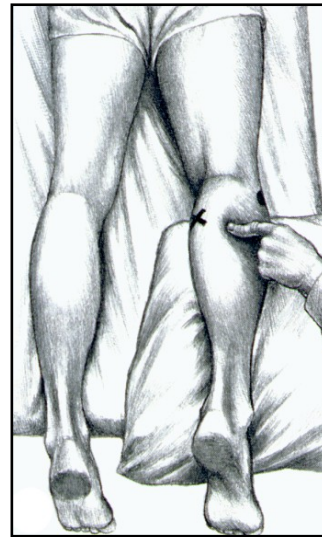

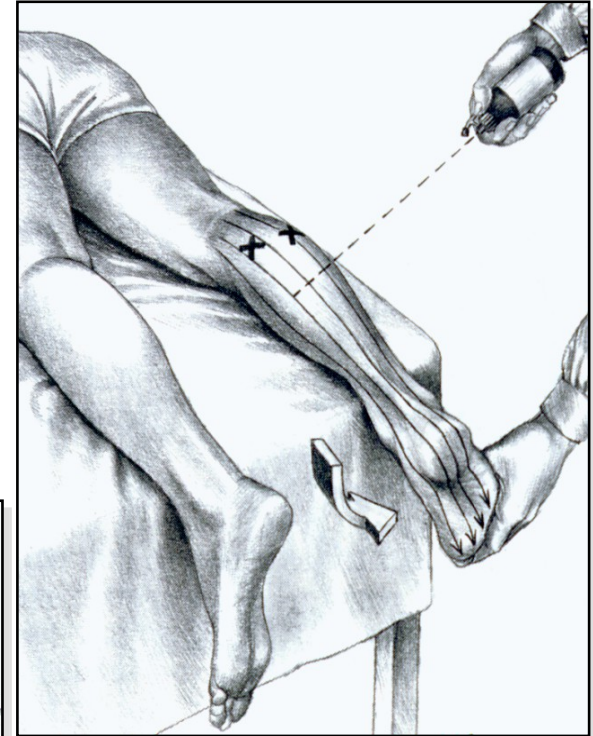

# MUSCULATURA INTRÍNSECA SUPERFICIAL DEL PEU (I)



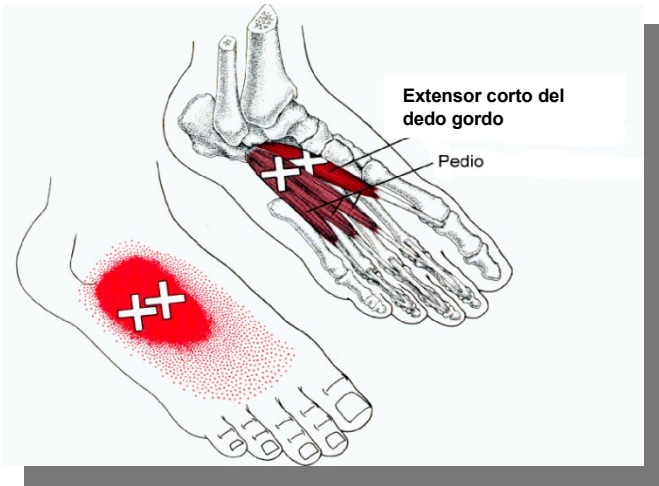

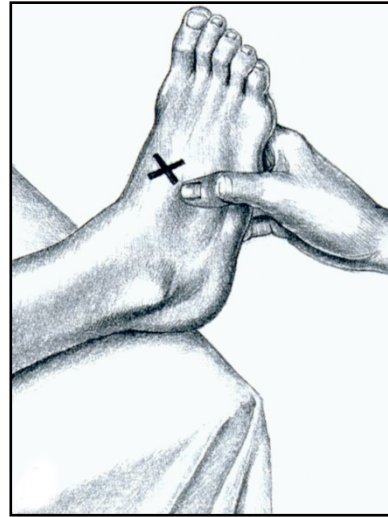

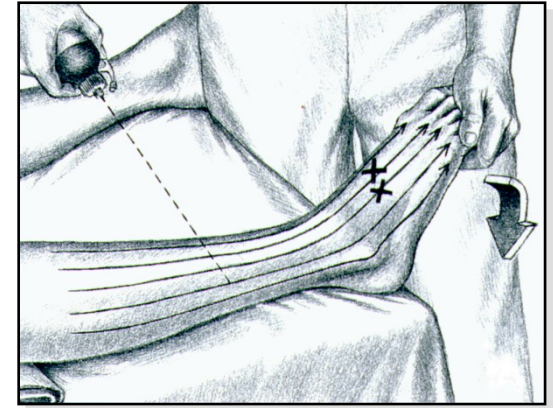

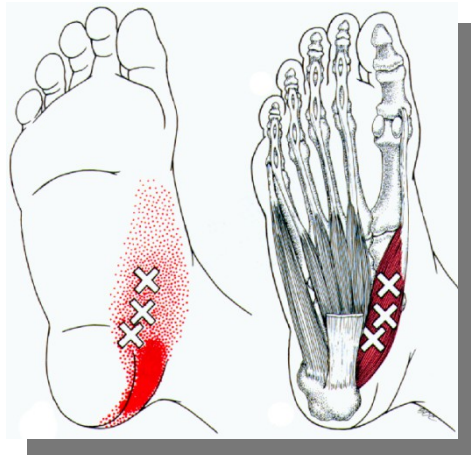

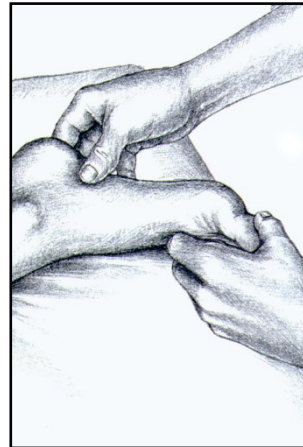

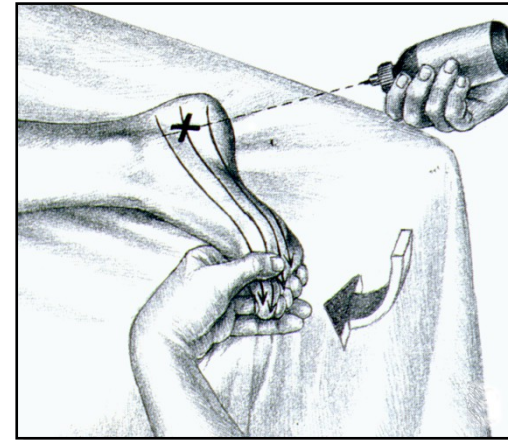

Abductor  
1r dit



# MUSCULATURA INTRÍNSECA SUPERFICIAL DEL PEU (II)



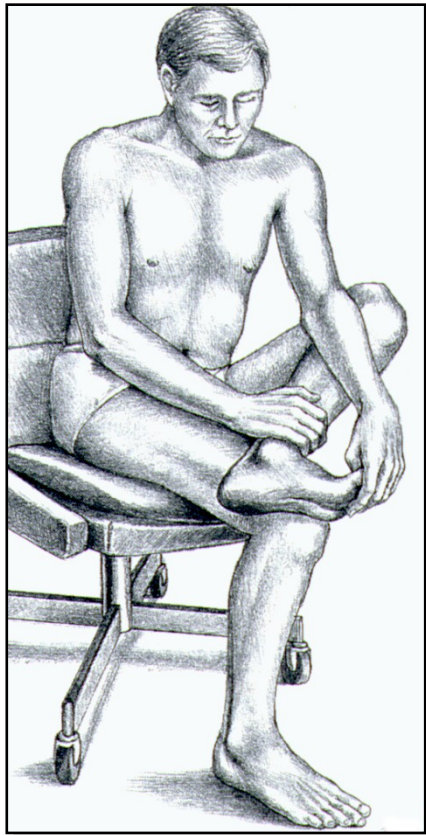

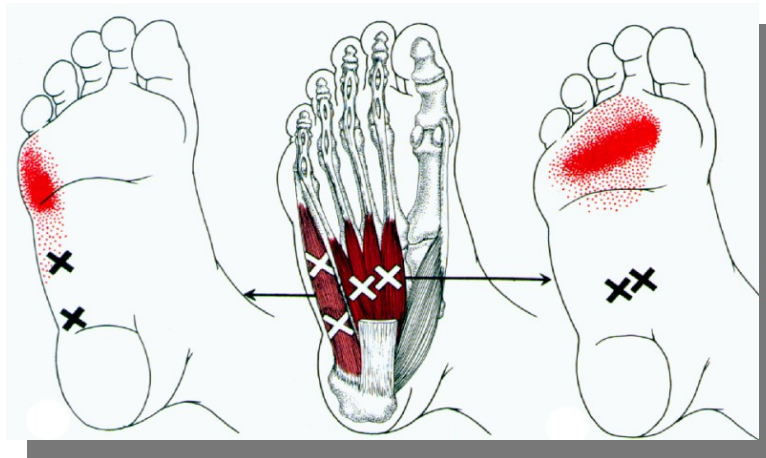

Abductor 5è dit i flexor curt dits



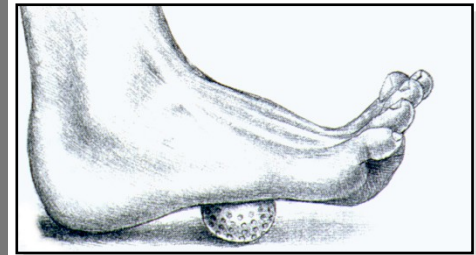

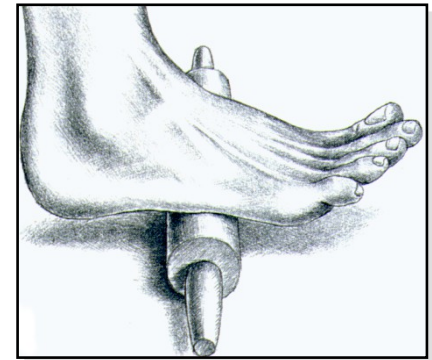

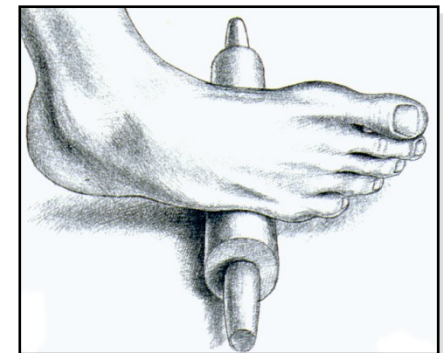

# MUSCULATURA INTRÍNSECA PROFUNDA DEL PEU (I)



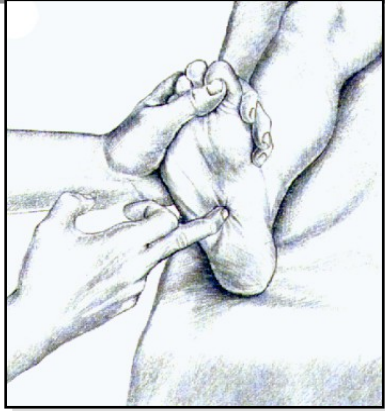

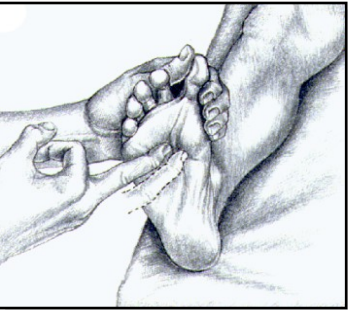

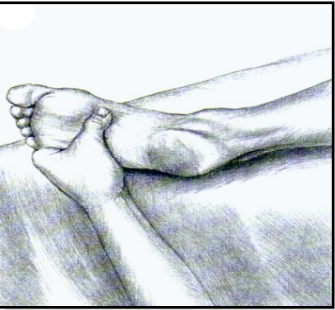

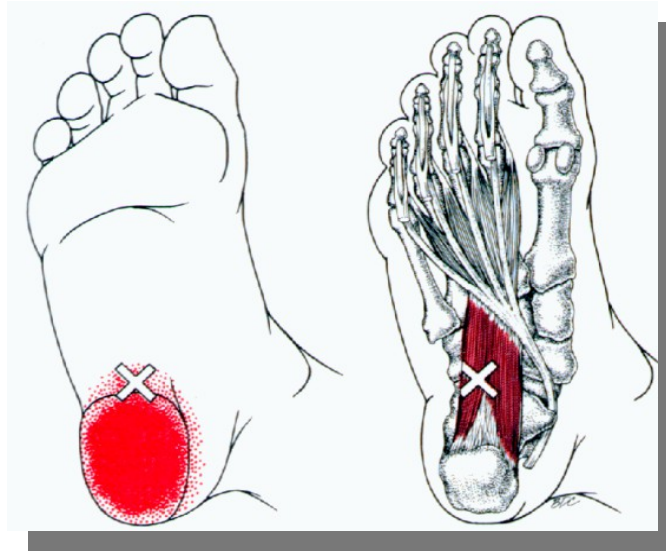

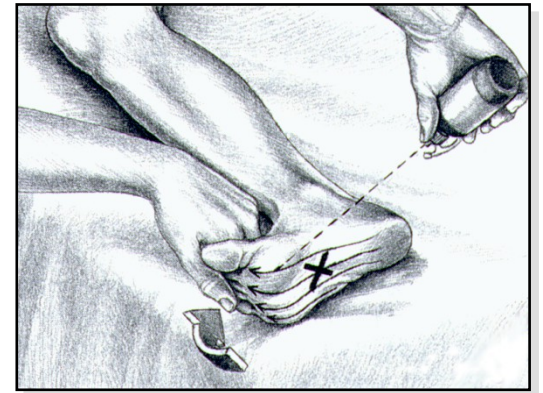

**QUADRAT  
PLANTAR**